ANUMANDLA GOPALREDDY 01/11/2022 17:35:06

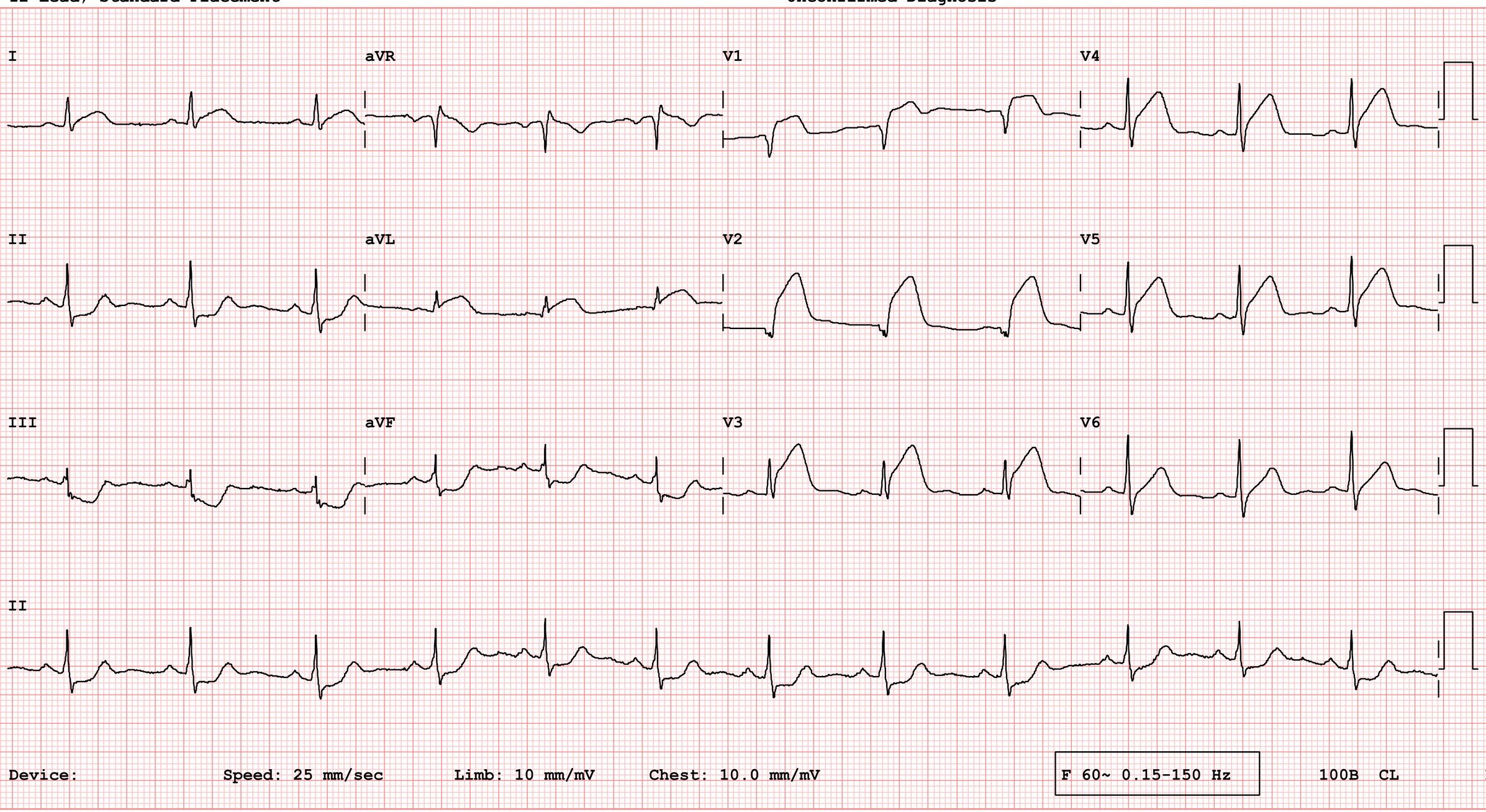
50 Years Male SRINIVASA HEART CENTRE,HNK,WGL.

Rate	74	. SINUS RHYTHM.....normal P axis, V-rate 50- 99
RR	811	. EXTENSIVE ANTERIOR INFARCT, POSSIBLY ACUTE.....Q >35mS, ST >0.15mV, V1-V6
PR	163	. ABNORMAL T, CONSIDER ISCHEMIA, INFERIOR LEADS.....T <-0.20mV, II III aVF
QRSD	79	. BASELINE WANDER IN LEAD(S) V1,V2
QT	377	
QTcB	419	
QTcF	404	
--AXIS--		
P	58	
QRS	3	
T	-18	

- ABNORMAL ECG -

>>> Acute MI <<<

12 Lead; Standard Placement Unconfirmed Diagnosis



Device: Speed: 25 mm/sec Limb: 10 mm/mV Chest: 10.0 mm/mV F 60~ 0.15-150 Hz 100B CL P?